MitraClip After Failed Surgical Mitral Valve Repair

Hilmi Alnsasra

- A 63-year-old male s/p remote mitral valve repair with a 28-mm Cosgrove annuloplasty ring in 1999.
- Chronic heart failure (NYHA class III), recurrent HF hospitalizations.
- The patient refused re-surgery a decision for TEER was made by the heart team (EuroScore II 3.0%).











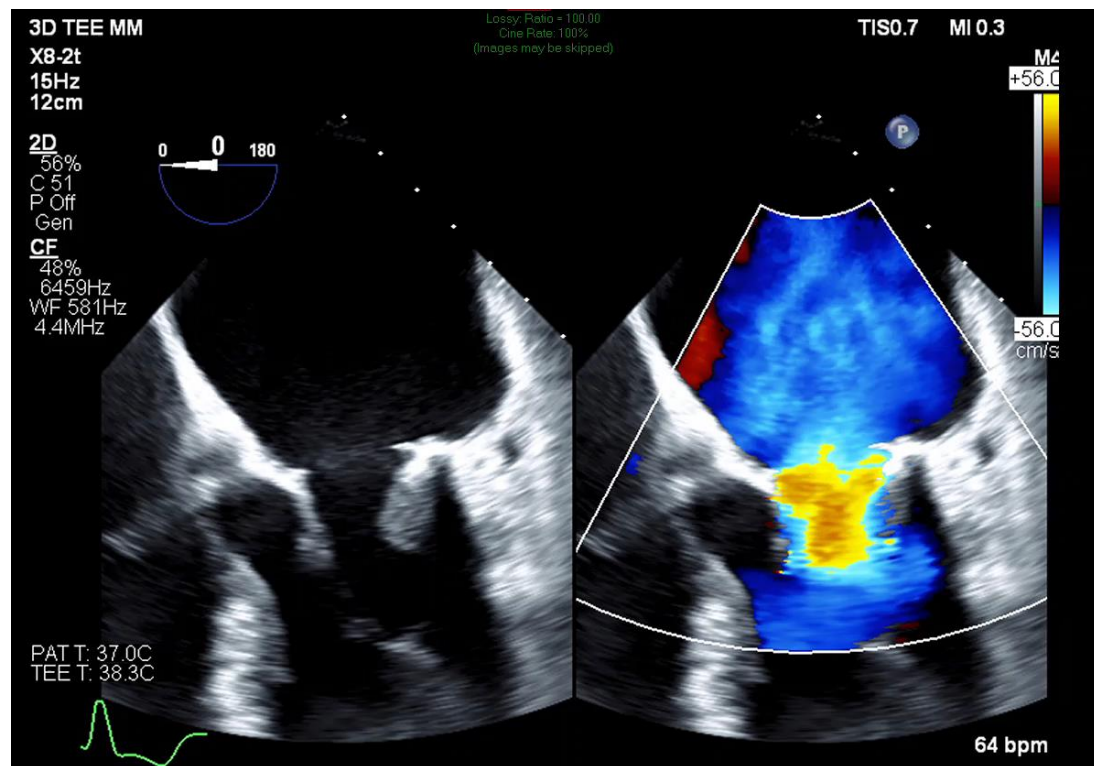

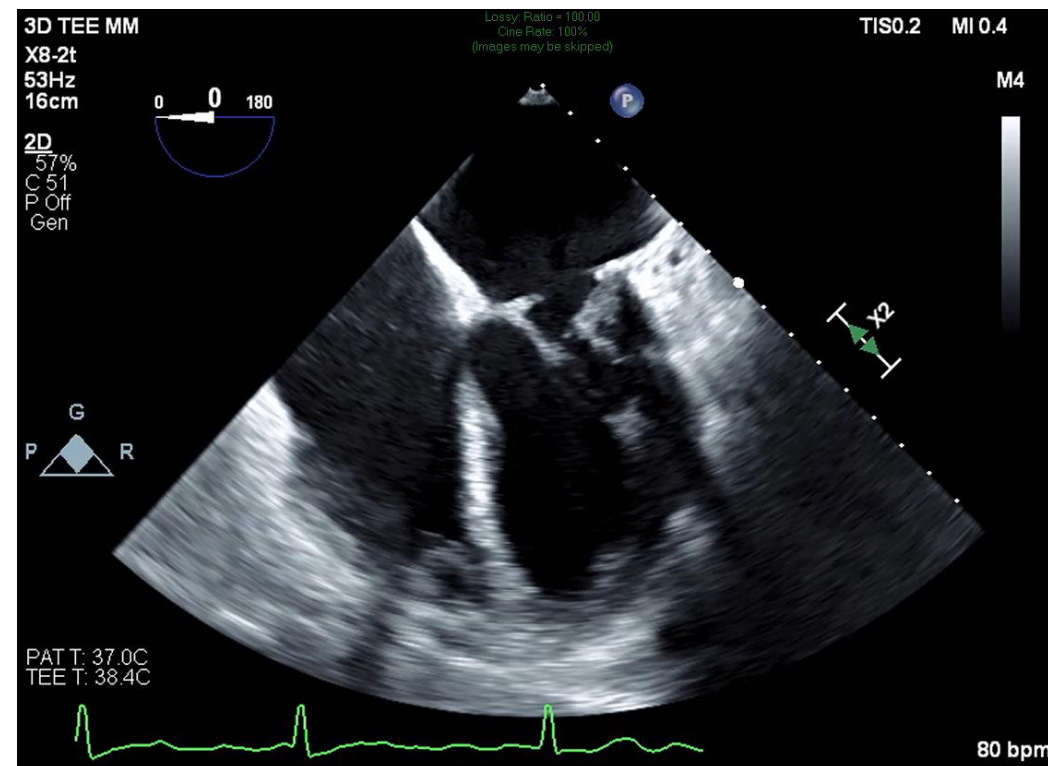

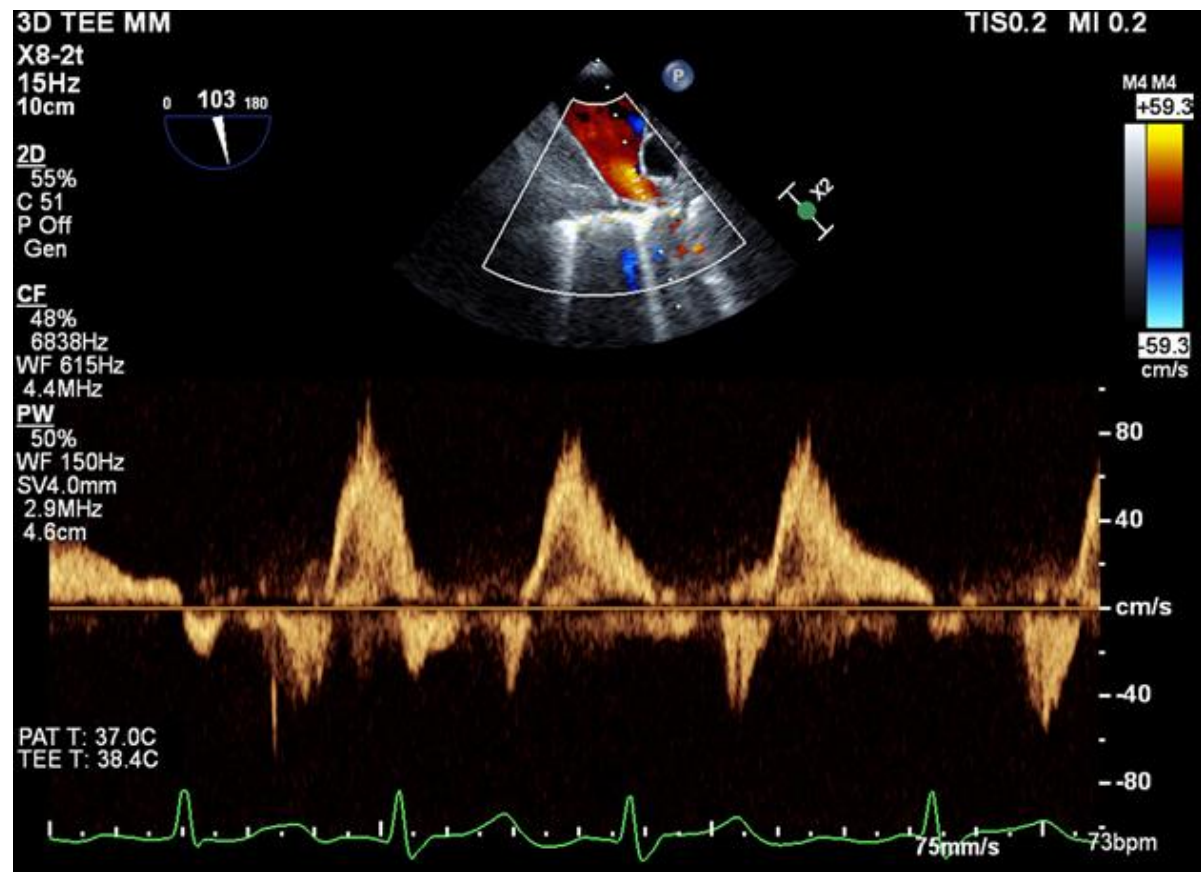

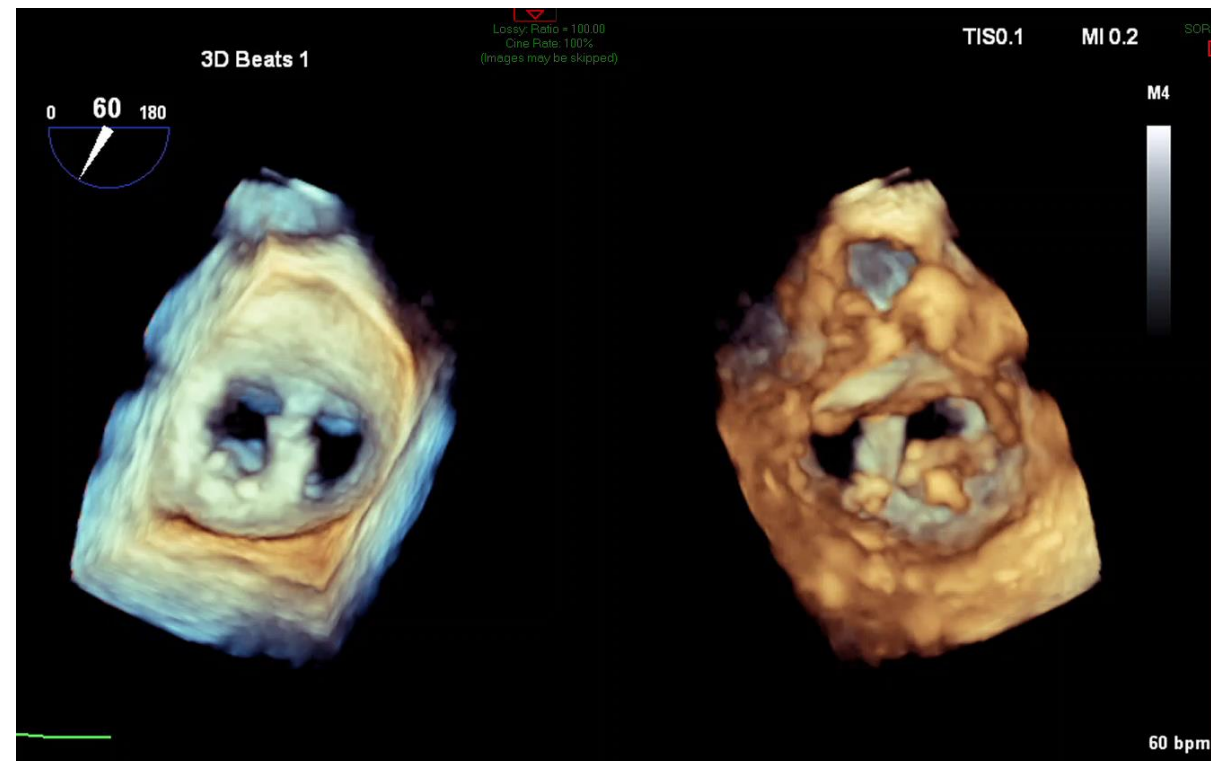

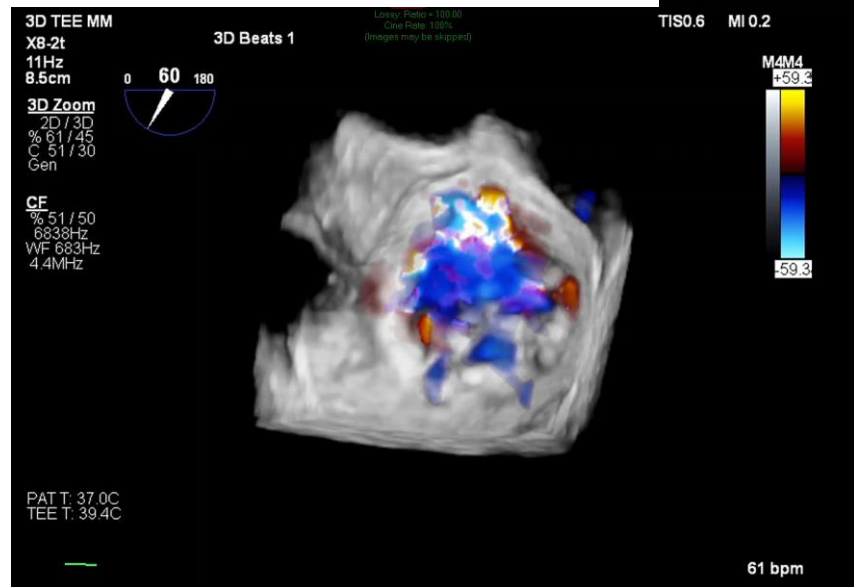

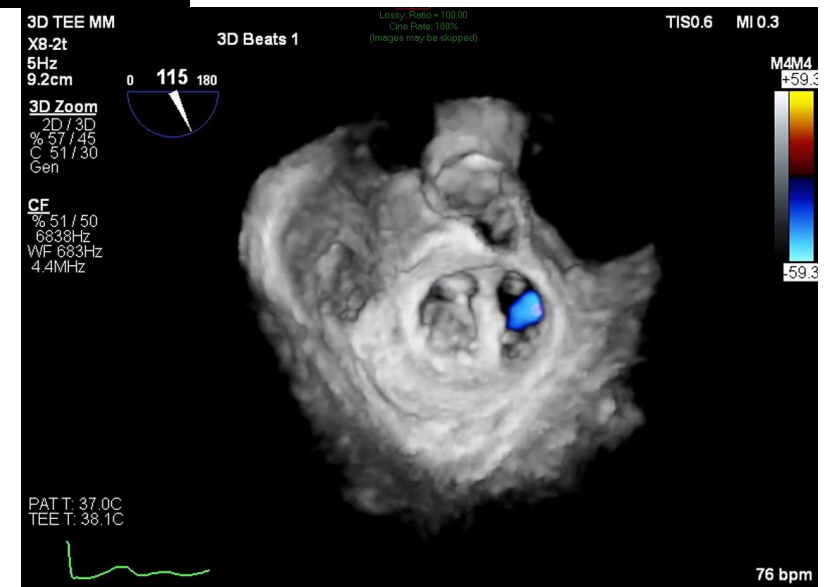

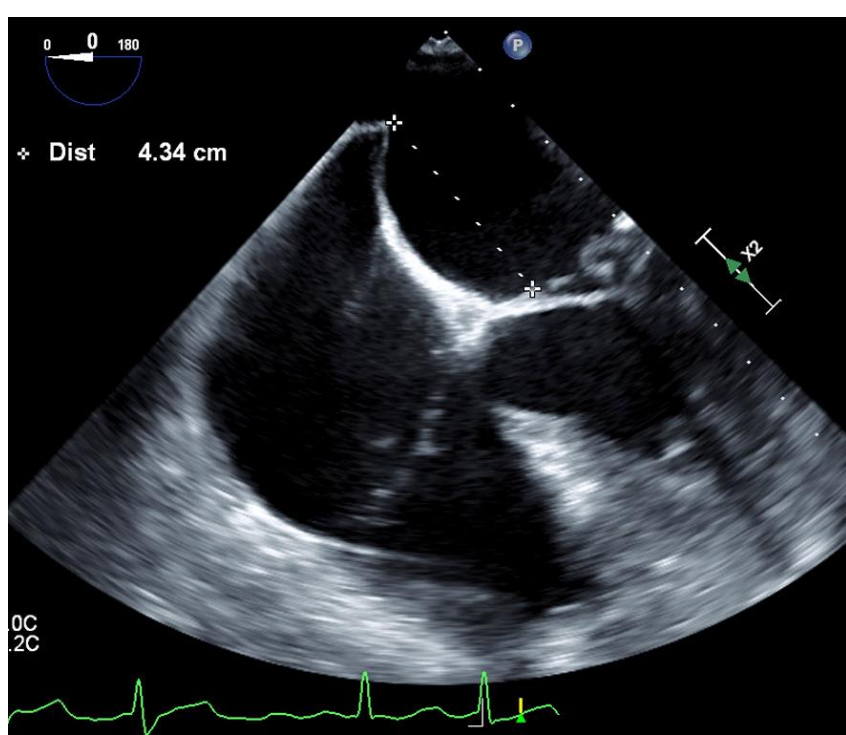

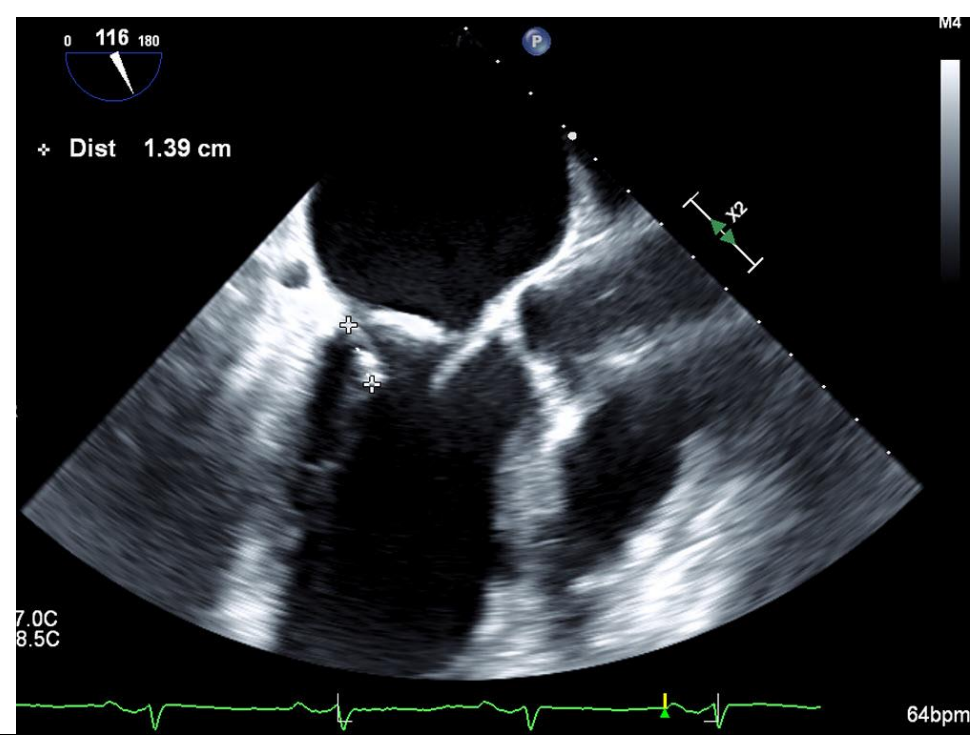

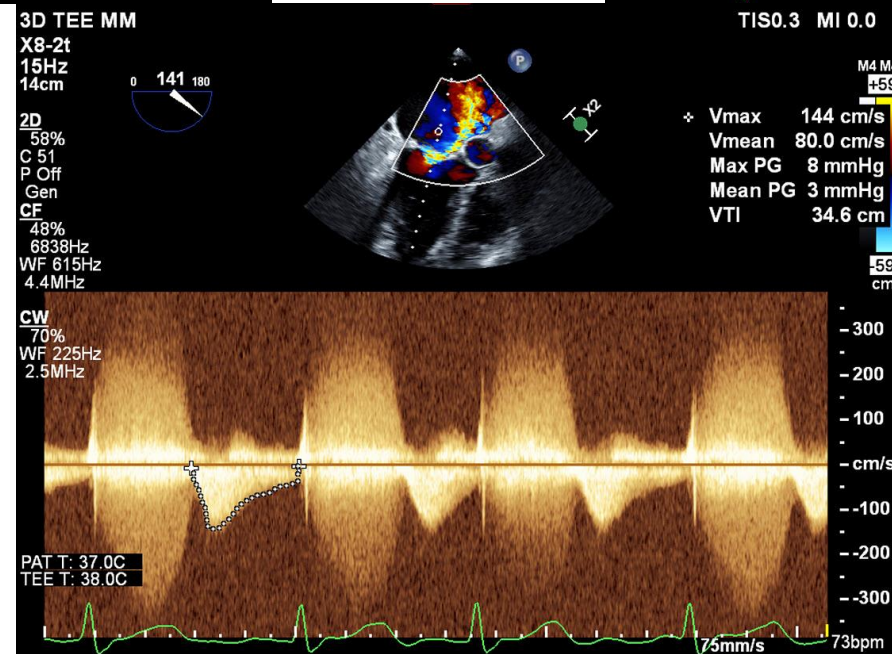

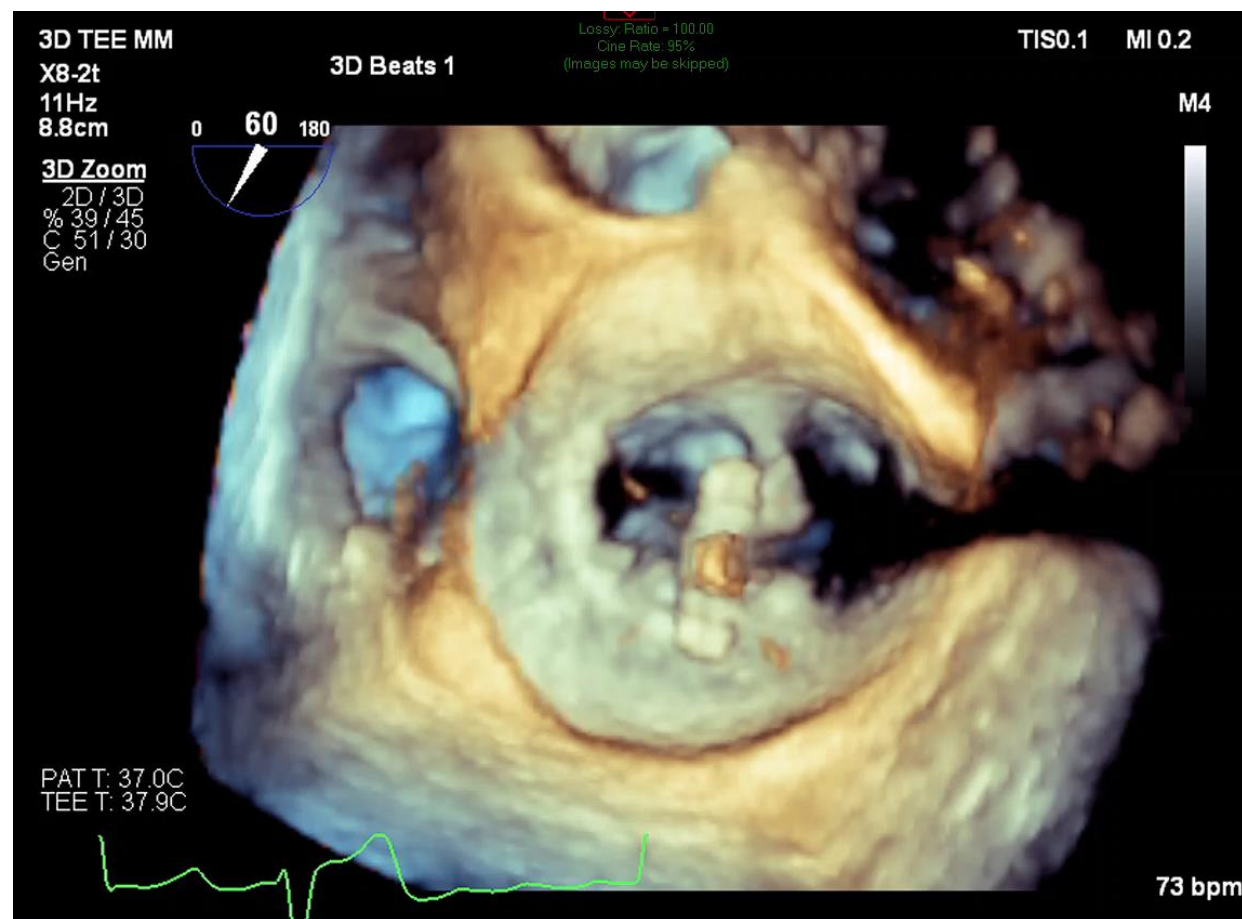

3D TEE MM
X8-2t
27Hz
12cm

xPlane
54%
54%
51dB
P Off
Gen

Lossy Ratio: 100.00
Cine Rate: 100%
(Images may be skipped)

TIS0.2 MI 0.4

M4

60
8

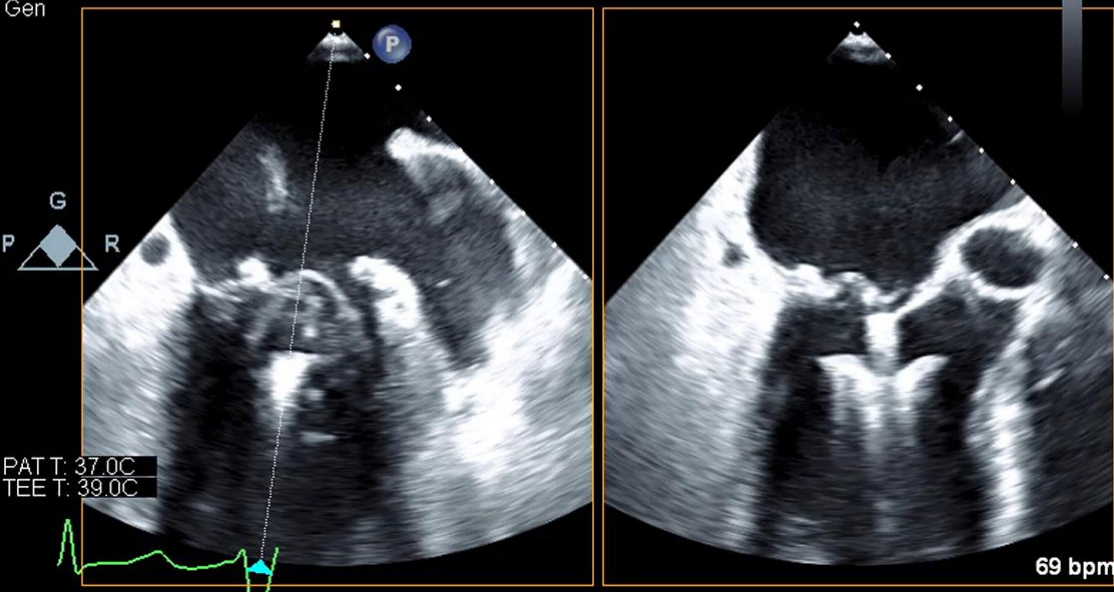

xPlane

56%
56%
51dB
P Off
Gen

P G R

PAT T: 37.0C
TEE T: 38.1C









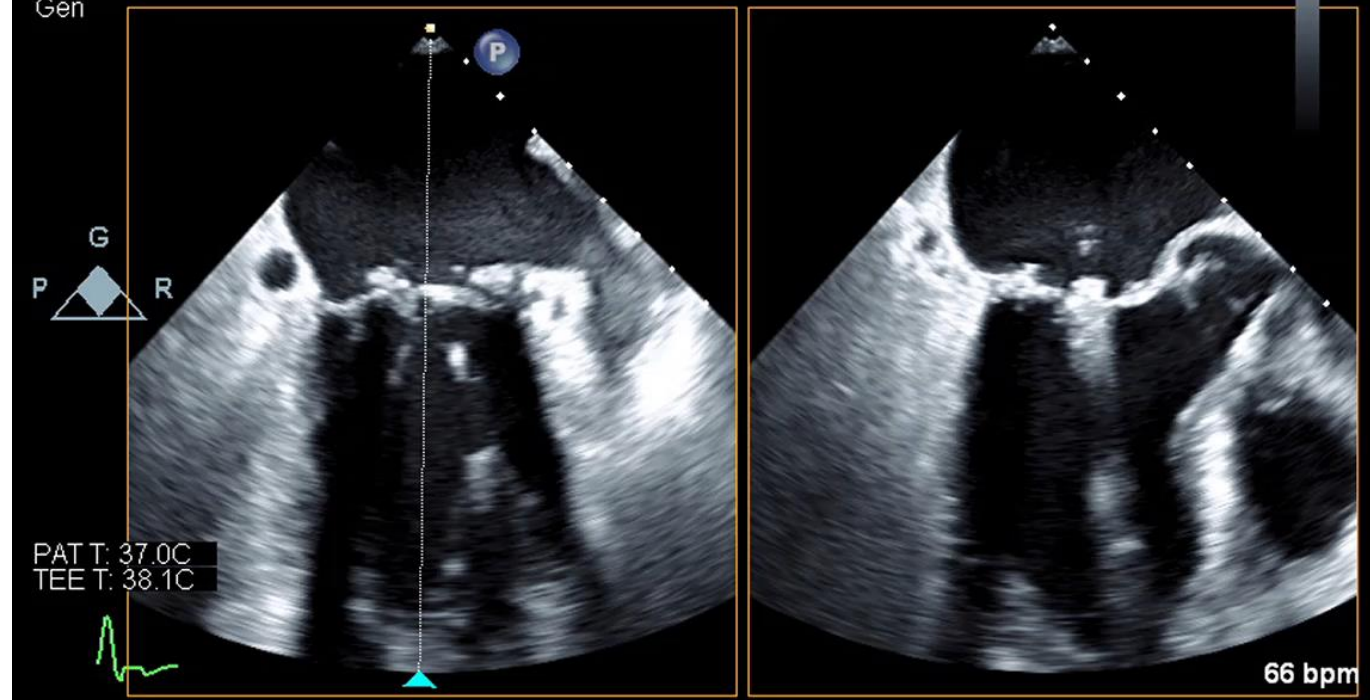

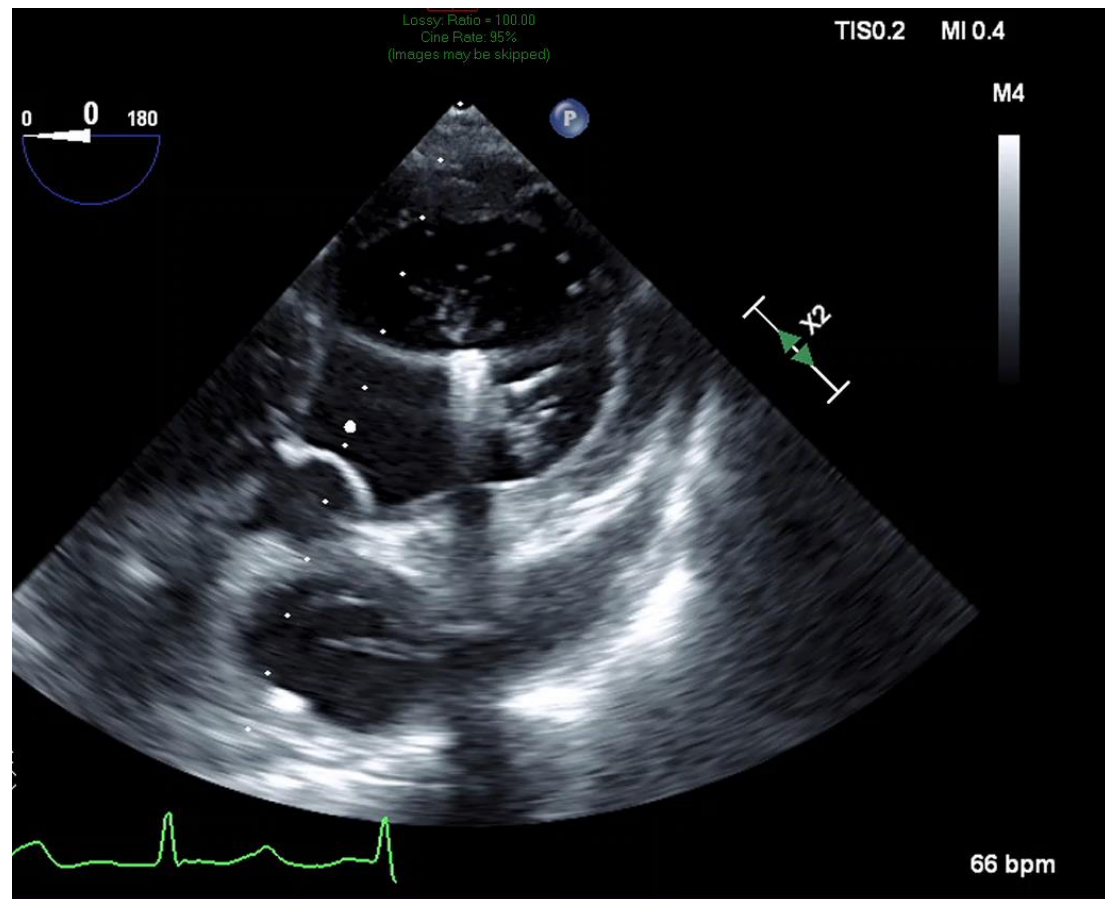

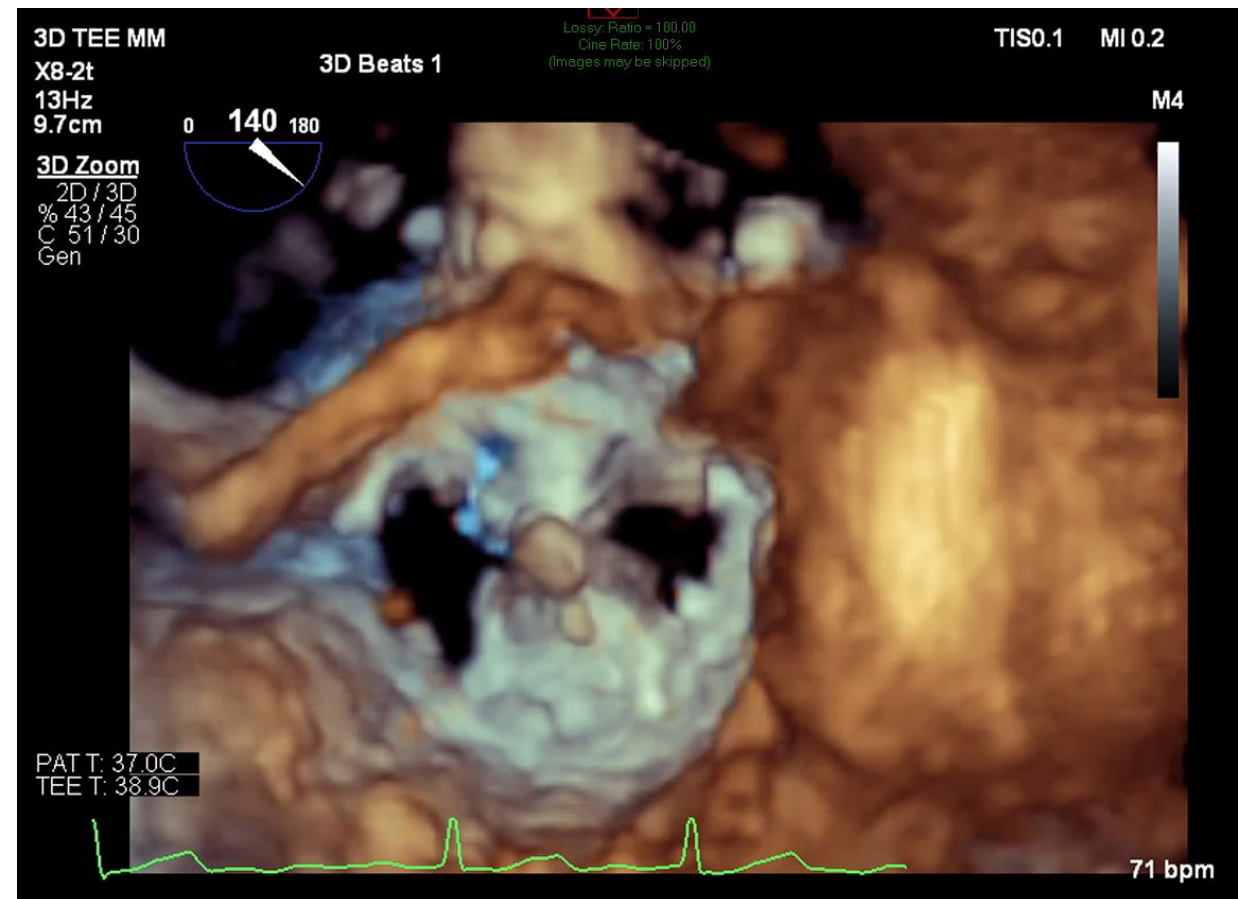

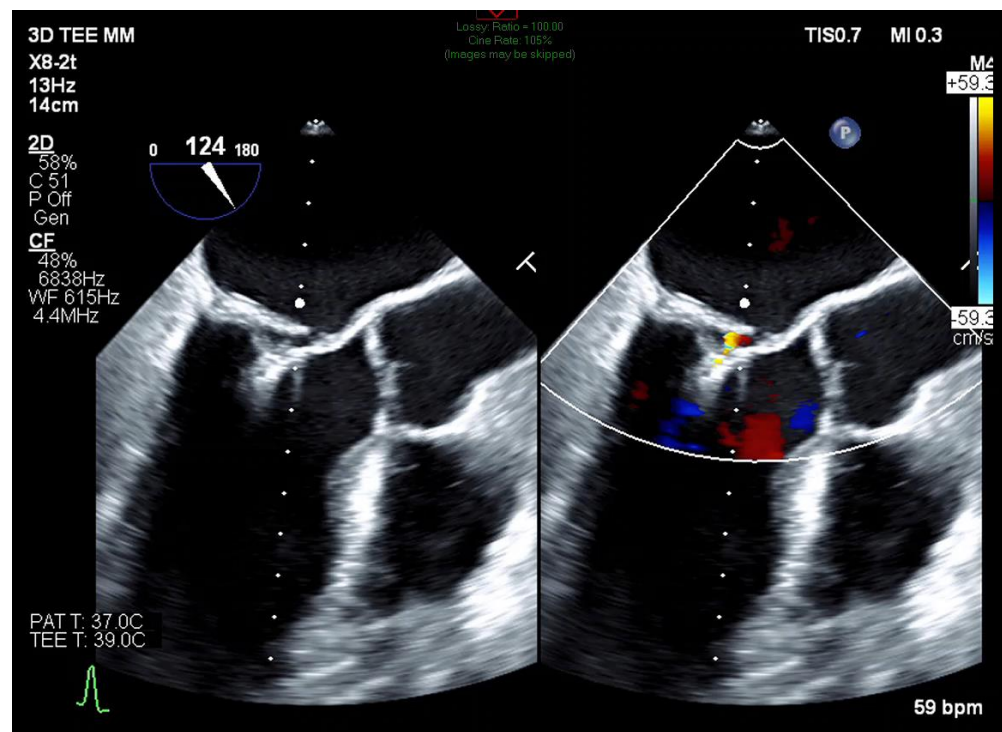

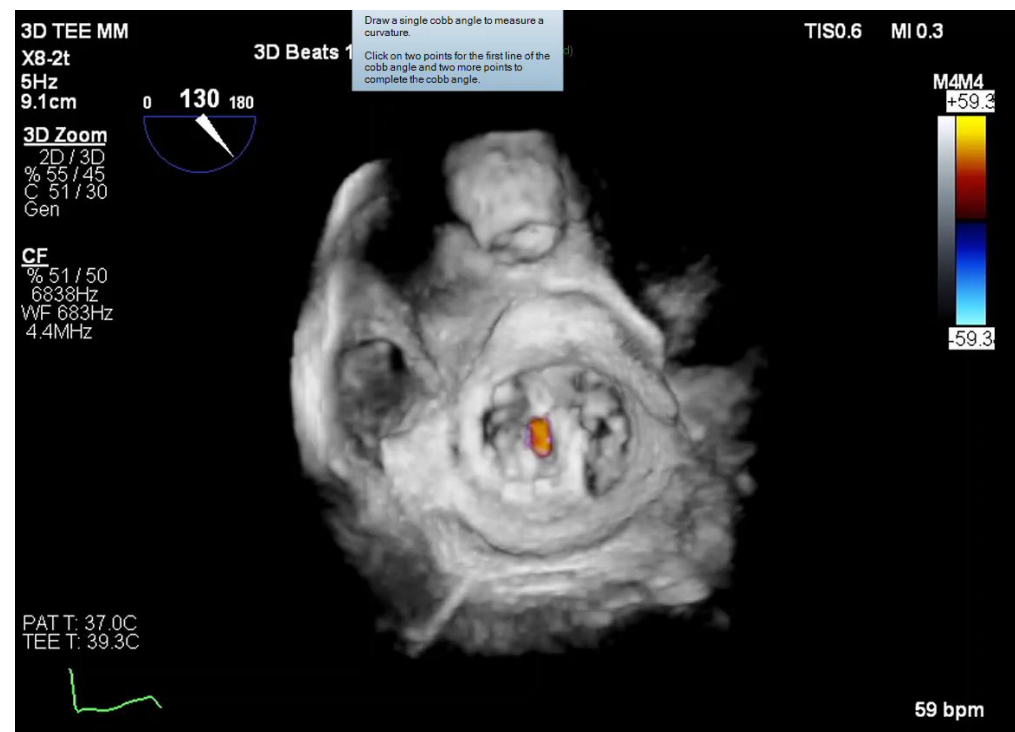

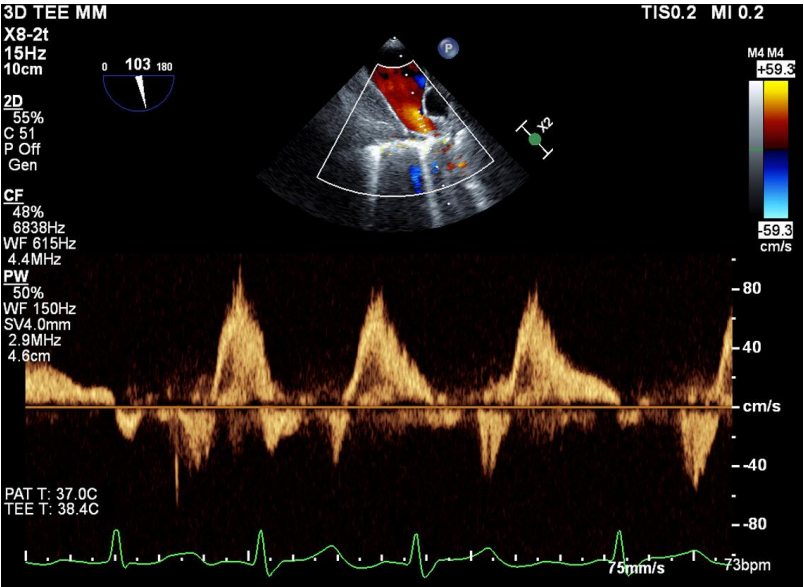

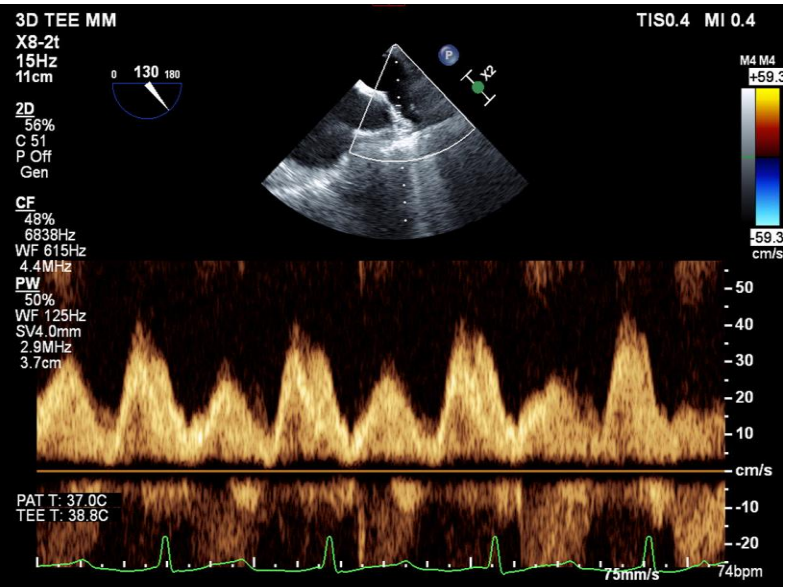

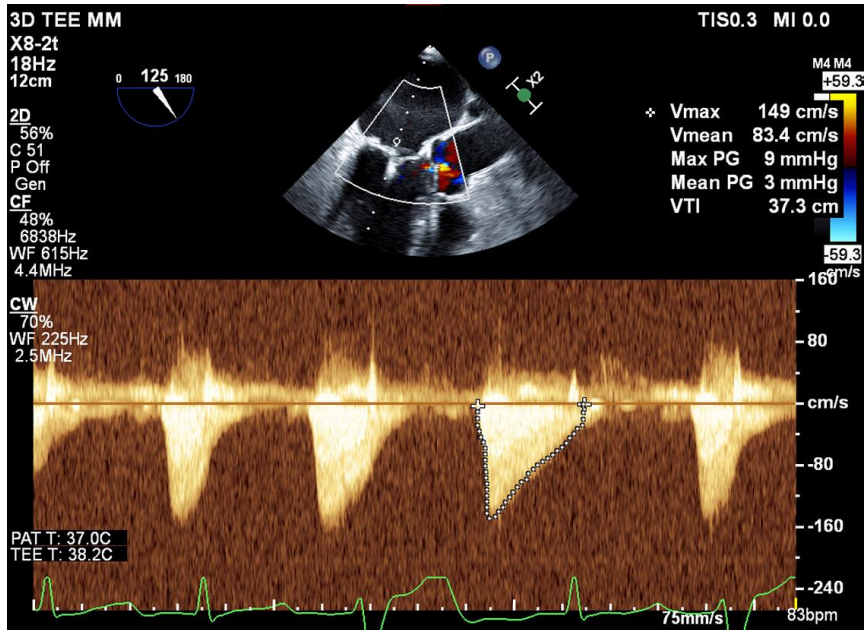

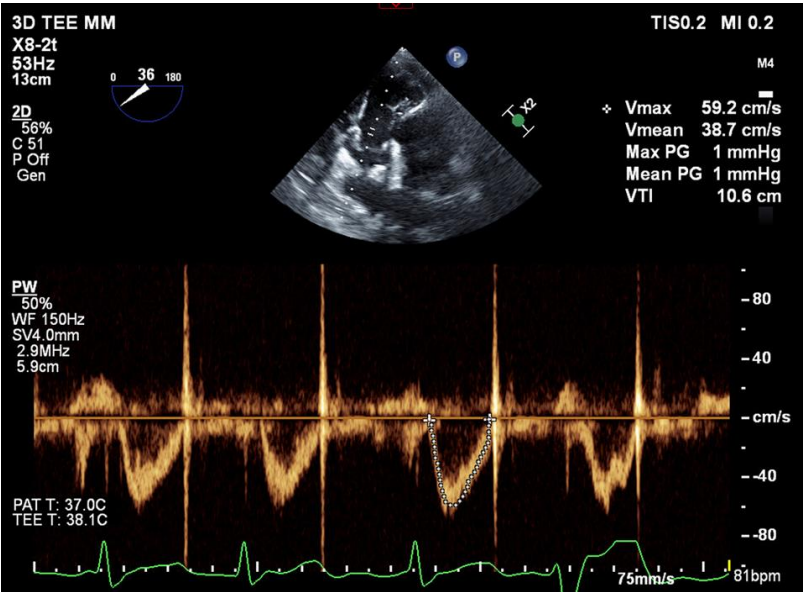

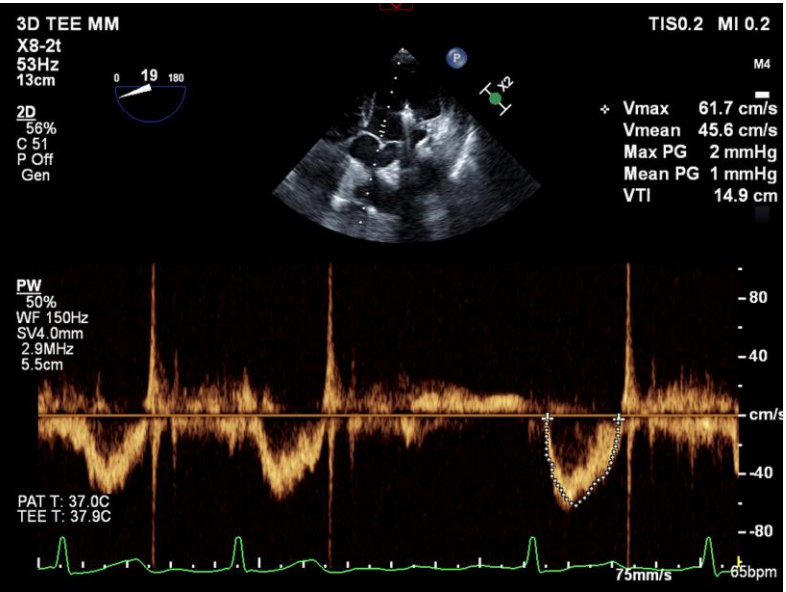

Thank you !